## Foot & Ankle Orthopedic Surgeon / Limb Lengthening & Deformity Correction



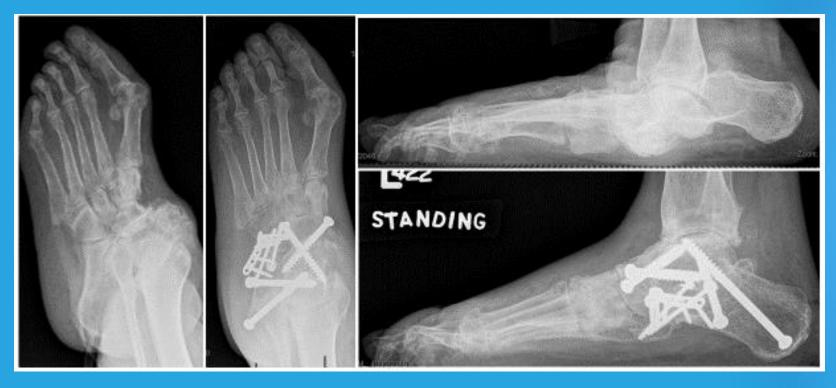

Triple arthrodesis for a dislocated subtalar joint Elderly patient has a distant history of trauma approximately 20 years ago with a dislocation of the subtalar joint. The joint was realigned and then fused as well as the talonavicular and calcaneocuboid joints.